

Surgical excision of a lobular capillary hemangioma of the upper lip after percutaneous embolization: A case report

*Original*

Surgical excision of a lobular capillary hemangioma of the upper lip after percutaneous embolization: A case report / Appendino, Paolo; Guaschino, Luca; Bezzi, Marta; Mosso, Luciano; Scatà, Ernesto. - In: SURGERY CASE REPORTS. ADVANCES AND TECHNIQUES. - ISSN 2950-1032. - Volume 5:(2025). [10.1016/j.sycrs.2025.100096]

*Availability:*

This version is available at: 11583/2999388 since: 2025-04-19T09:28:21Z

*Publisher:*

Elsevier

*Published*

DOI:10.1016/j.sycrs.2025.100096

*Terms of use:*

This article is made available under terms and conditions as specified in the corresponding bibliographic description in the repository

*Publisher copyright*

(Article begins on next page)



# Surgical excision of a lobular capillary hemangioma of the upper lip after percutaneous embolization: A case report

Paolo Appendino<sup>a,1</sup>, Luca Guaschino<sup>a,1</sup>, Marta Bezzi<sup>a,\*,1</sup>, Luciano Mosso<sup>b,1</sup>, Ernesto Scatà<sup>a,1</sup>

<sup>a</sup> Department of Dentistry and Oral Surgery, AO Ordine Mauriziano, Turin, Italy

<sup>b</sup> Pathology Unit, AO Ordine Mauriziano, Turin, Italy

## ARTICLE INFO

### Keywords:

Lobular capillary hemangioma  
Microembolization  
Lip

## ABSTRACT

A 22-year-old male presented with a nodular subcutaneous lesion on the left upper lip. Ultrasound examination of the superficial tissues (Ecography) revealed a heterogeneously hyperechoic formation with small-caliber, high-flow vessels embedded in a probable adipose component. The suspected diagnosis was a hemangiomatous neoplasm. Given the lesion's vascular nature and its location in a highly delicate area, a percutaneous embolization was performed prior to surgical excision to reduce intraoperative bleeding risk. Surgery was subsequently carried out without complications. Post-operative istopathological analysis confirmed the diagnosis of lobular capillary hemangioma (LCH), a benign vascular tumor that primarily affects the skin and mucous membranes. LCH is often associated with local trauma and is characterized by rapid growth, which may raise suspicion for malignancy. While surgical excision remains the definitive treatment, the vascular nature of the lesion poses a risk of significant hemorrhage, particularly in highly vascularized regions such as the face and oral cavity. This case highlights the importance of preoperative embolization as a valuable adjunct in the surgical management of LCH. By reducing blood flow to the lesion, embolization minimizes intraoperative bleeding, facilitates complete excision, and improves surgical outcomes. The use of this technique is particularly advantageous in challenging anatomical sites where excessive bleeding could complicate the procedure. Further studies are warranted to explore the broader applicability of embolization in the treatment of vascular tumors in sensitive regions.

## 1. Introduction

Lobular Capillary Hemangioma (LCH) is a benign vascular tumor affecting skin and mucous membranes [1,2].

It is also identified as Pyogenic Granuloma (PG), so named by Hartzell in 1904, although it is not related to pus and does not have the histological appearance of granuloma [3,4,5].

It predominantly affects women to men in a 2:1 ratio and the peak incidence occurs in the second decade of life [4,6].

It manifests itself in a sessile or exophytic and pedunculated form with a smooth or lobulated, compressible, asymptomatic, and painless surface on palpation [4,6].

Often occurs profuse bleeding due to minor trauma during chewing. It is characterized by an initial phase of rapid growth, followed by stabilization, and can occasionally regress [3].

Histologically, the lesion shows connective tissue with a distinct

lobular structure with a central vessel and an aggregate of well-formed capillaries in the periphery [3]. At the oral level, it is localized in most cases (75–77 %) at the gingival level, the other areas less frequently affected are the lips, tongue, oral mucosa, and palate [6,7,8,9].

The main etiological factors are traumas, low-grade trauma, or chronic irritation associated with poor oral hygiene contribute to the growth and development of the oral LCH. Some authors also argue that it is the result of hormonal changes, estrogens, and sex hormones, especially during pregnancy, and the intake of drugs is associated with some variants of LCH (antiretroviral, antineoplastic, immunosuppressive) [10].

LCH clinically enters a differential diagnosis with peripheral giant cell granuloma, metastasis of malignant tumors, hemangioma, inflammatory gingival hyperplasia, non-Hodgkin's lymphoma, Kaposi's sarcoma, peripheral ossifying fibroma [11]. The definitive diagnosis is histological.

\* Corresponding author.

E-mail addresses: [pappendino@mauriziano.it](mailto:pappendino@mauriziano.it) (P. Appendino), [luca.guaschino@gmail.com](mailto:luca.guaschino@gmail.com) (L. Guaschino), [martabuzzi@yahoo.it](mailto:martabuzzi@yahoo.it) (M. Bezzi), [imosso@mauriziano.it](mailto:imosso@mauriziano.it) (L. Mosso), [escata@mauriziano.it](mailto:escata@mauriziano.it) (E. Scatà).

<sup>1</sup> These authors contributed equally to this work

<https://doi.org/10.1016/j.sycrs.2025.100096>

Received 17 January 2025; Received in revised form 7 February 2025; Accepted 20 March 2025

Available online 1 April 2025

2950-1032/© 2025 The Author(s). Published by Elsevier Inc. This is an open access article under the CC BY-NC-ND license (<http://creativecommons.org/licenses/by-nc-nd/4.0/>).

## 2. Case report

The patient, a 22-year-old male, refers to our clinic presenting a hemangiomatic swelling involving the left half of the upper lip. The young patient is in good health and denies allergies and medication intake. He does not smoke and is not an alcohol abuser.

He reports the appearance of the lesion a couple of years ago, following a traumatic event, with a progressive increase in volume and often subject to bleeding.

On extraoral examination, the malformation appears smooth, erythematous, and not painful on palpation.

The preliminary examinations included an echography of the superficial tissues in which an unevenly hyperechoic formation of 27 × 15 mm was observed [Figs 1–2], containing some small caliber high-flow vessels immersed in a probably adipose component.

We opted to perform a microembolization of the malformation given the high-flow vascular component, which could cause excessive bleeding during surgery, with a consequent increase in surgical risk.

The vascular surgeon performed a percutaneous embolization of the swelling through a right femoral access and a selective angiographic study of the neof ormation was performed with a triple coaxial catheter.

This malformation was embolized with a mixture of Glubran and ultrafluid Lipidol in a ratio of 1: 2 to the total dose of 0.15 cc. [Figs 3–4–5–6].

The angiographic result was satisfactory and resulted in the almost complete exclusion of the known malformation. Hemostasis of the access site was achieved with the StarClose system and compression bandage.

3 weeks after embolization, surgical resection of the lesion was performed after local anesthesia [Figs 7–8–9–10–11–12].

At histology, the diagnosis of globular capillary hemangioma with the widespread granulomatous reaction of the giant cell type (the result of the previous embolization procedure) was confirmed [Figs 13–14–15].

Two special histological stains of the malformation were performed:

1. a Masson trichrome for the connective tissue: which highlighted the fibrous tissue that buries the lesion (hence the adjective "lobular" which describes the neof ormation, and which connotes hemangiomas of pyogenic granuloma type) [Fig 16].
2. a stain for the elastic fibers: it highlights the structure of the vessel wall; most of them are altered by the lively gigantocellular granulomatous reaction linked to embolization, in-depth some have an average caliber, residual fields with smaller vessels such as capillaries [Fig 17].

Height of the lesion in Echography (15mm)

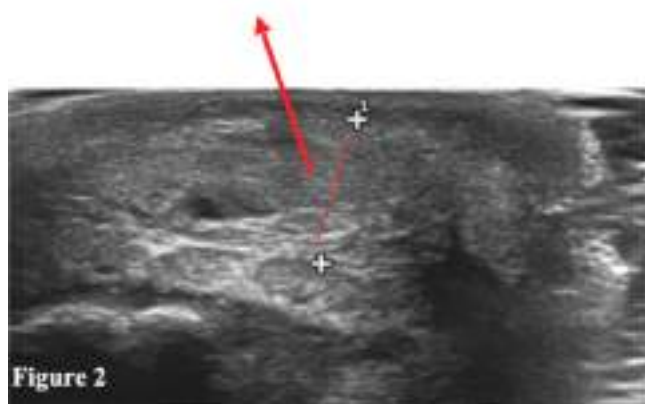

Figure 2. Height of the lesion in Echography (15 mm).



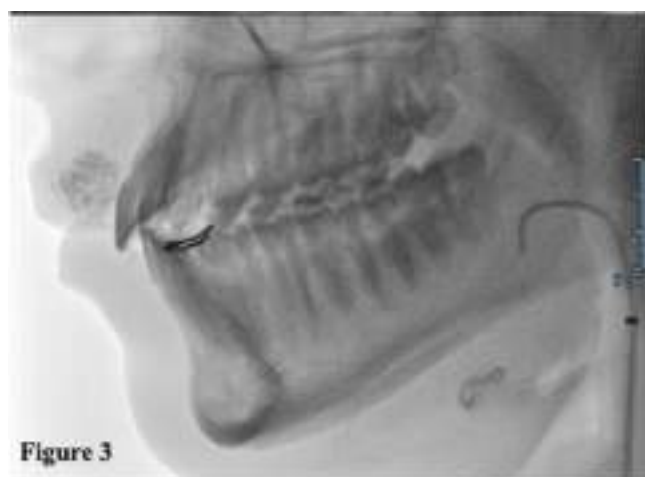

Figure 3. LCH Embolized.

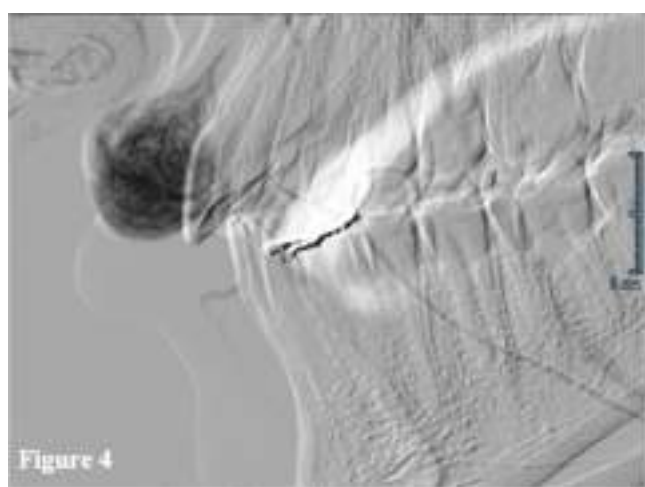

Figure 4. LCH Embolized.

Width of the lesion in Echography (27mm)

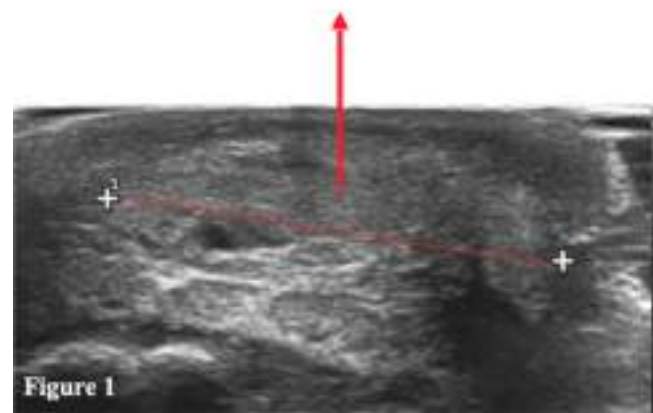

Figure 1. Width of the lesion in Echography (27 mm).

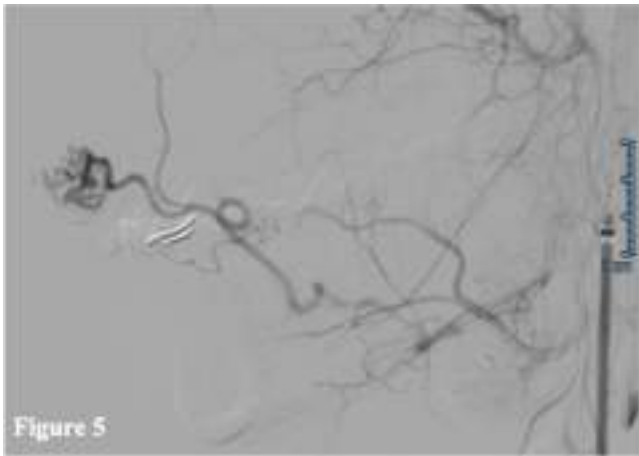

Fig. 5. LCH Embolized.

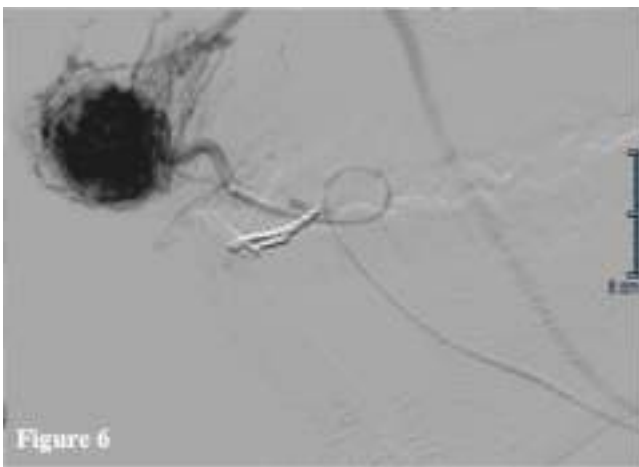

Fig. 6. LCH Embolized.



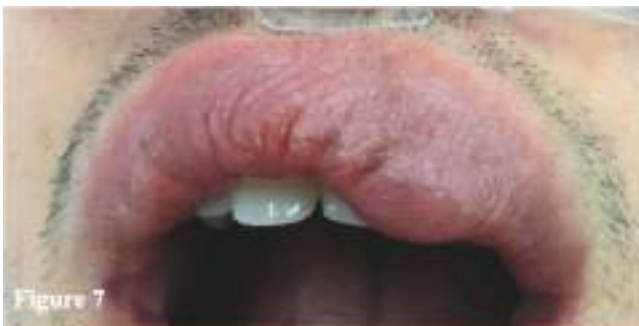

Fig. 7. Preoperative embolized LCH (extraoral vision).

One year after surgery there is no evidence of recurrence or visible scarring [Figs 18–19]

### 3. Discussion

The most common surgical treatment of lobular capillary hemangioma (LCH) is surgical excision; this involves the complete removal of the lesion through surgery. It is often used for large lesions or those in areas prone to repeated trauma. Excision can be combined with curettage and electrocautery to reduce the risk of recurrence.

The possible alternative treatment approaches for lobular capillary



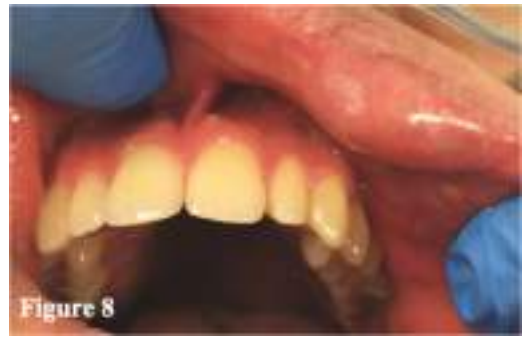

Fig. 8. Preoperative embolized LCH (intraoral vision).



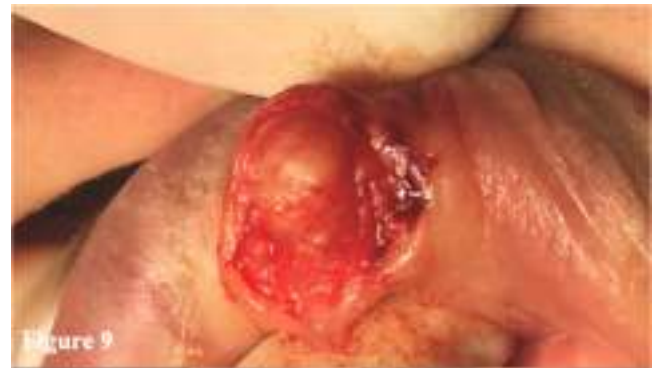

Fig. 9. LCH exposure after incision.



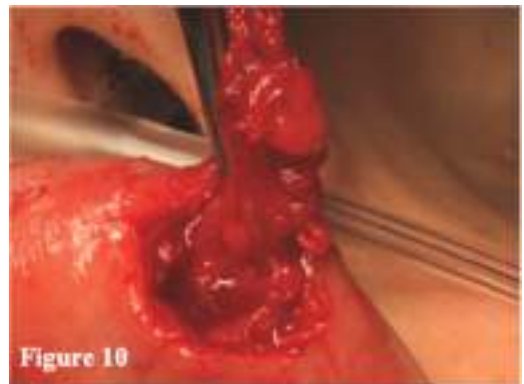

Fig. 10. LCH dissection and excision.



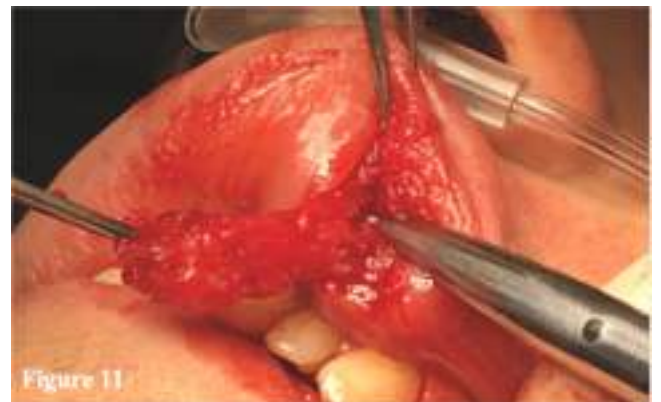

Fig. 11. LCH dissection and excision.

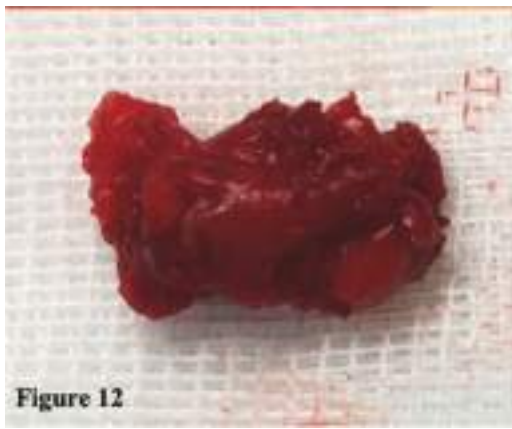

Fig. 12. LCH excised.



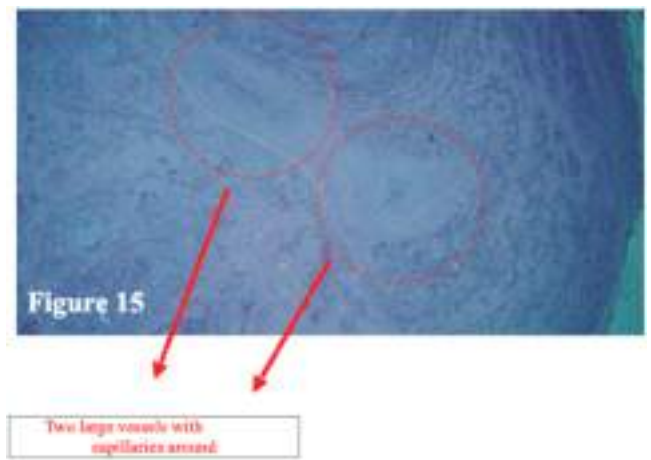

Fig. 15. Two large vessels with capillaries around.

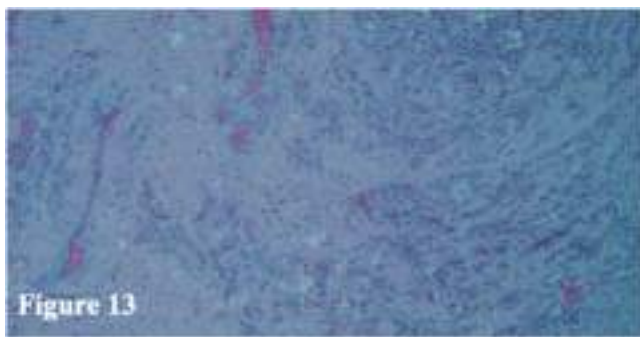

Fig. 13. Field to capillary hemangioma type.



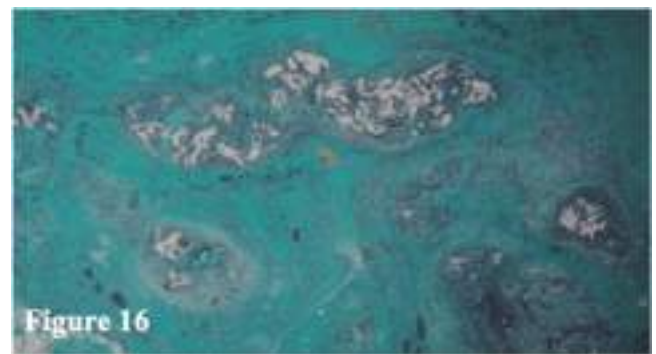

Fig. 16. A Masson trichrome for the connective tissue.

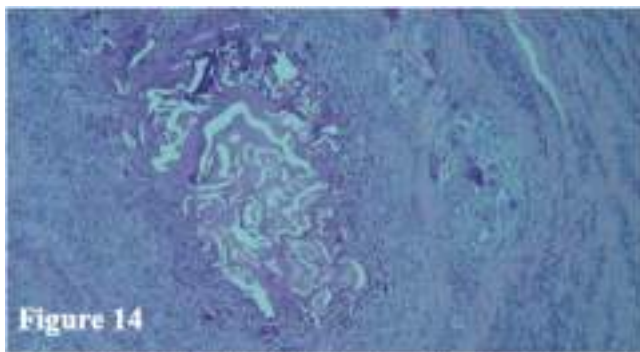

Fig. 14. Giant cell granulomatous reaction from microembolization.

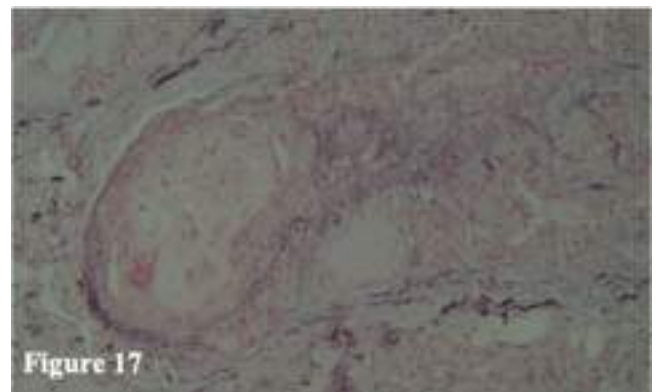

Fig. 17. A few residual elastic fibers (in black) of the wall of a vessel of a certain caliber with giant cell reaction in the lumen.

hemangioma proposed by the literature are:

- Curettage and electrocautery: curettage involves scraping the lesion with a specialized instrument, followed by electrocautery to control bleeding and destroy any remaining tissue. This technique is suitable for small lesions and has a low recurrence rate.
- Laser therapy: laser treatment, such as pulsed CO2 laser, the Nd:YAG, flash-lamp pulsed dye laser, is effective for small lesions or those in

cosmetically sensitive areas. The laser coagulates the blood vessels within the lesion, reducing bleeding and promoting regression.

The use of the laser has several benefits: ease of soft tissue ablation,



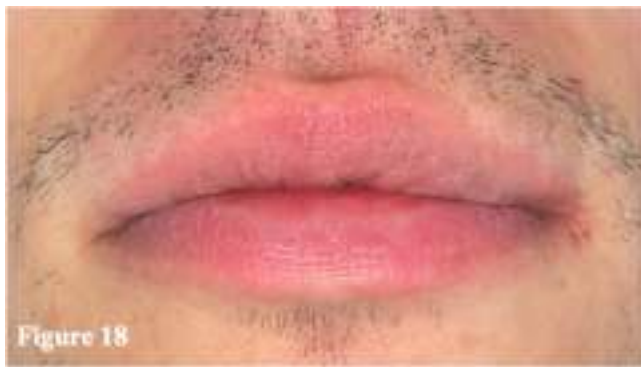

Fig. 18. 1 year after surgery: cutaneous side.



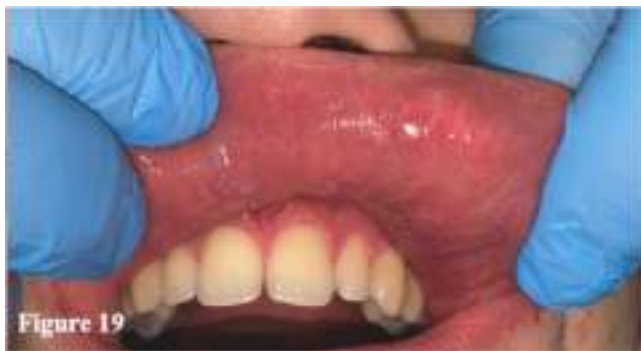

Fig. 19. 1 year after surgery: mucous side.

hemostasis, instant sterilization, reduced bacteremia, small wound contraction, reduced edema, minimal scar, no or few sutures, and greater patient acceptance. [8] The same author, however, reports that the use of the diode laser involves a high proliferative response on the part of fibroblasts and that this activity may be correlated with the eventual recurrence of the lesion observed in his case. The disadvantages, on the other hand, can include scars and deformities, especially in

the presence of lesions of considerable size, difficult surgical areas also limit their application. In addition, repeated treatments are usually necessary [12].

- Topical corticosteroid application: in some cases, the use of potent topical corticosteroids under occlusion can help reduce inflammation and lesion size. However, this approach is less common and usually reserved for specific situations.
- Cryotherapy: the application of liquid nitrogen to freeze the lesion is a method used for small pyogenic granulomas. Cryotherapy destroys the affected tissue, which eventually falls off, allowing the underlying skin to regenerate.
- Sclerotherapy: injecting sclerosing agents into the lesion induces the closure of blood vessels, leading to lesion regression. This method is less common but can be considered in selected cases.
- The choice of treatment depends on various factors, including lesion size and location, patient age and health status, and individual preferences. A thorough clinical evaluation is essential to determine the most appropriate therapeutic approach. [9,11,12]

Embolization aims to restore function and prevent complications related to bleeding [13]. The microembolization used in our case allowed the complete surgical removal of the LCH with minimal blood loss [14]. As also noted by Forman in his case [15].

In the case of large lesions and areas of high aesthetic importance, embolization can be a valid support in the pre-surgical phase. Avoiding excessive bleeding during surgery allows for excellent viability and the removal of the lesion completely, reducing the risk of recurrence. It also reduces the risk of wound bleeding and creating marked deformities.

Microembolization, properly performed, is a valid tool for treating LCH in aesthetic areas and areas at high risk of bleeding. It allows to perform the excision surgery reducing the risks, improving the prognosis, and reducing the risk of recurrence. The recurrence rate of LCH treatment is approximately 16 % due to incomplete lesion removal, the failure to remove the etiological factors, or to re-injury at the site of the lesion [7].

It is, therefore, necessary to evaluate the size, position, and severity of the lesion in the presence of LCH, in order to implement the most suitable treatment.



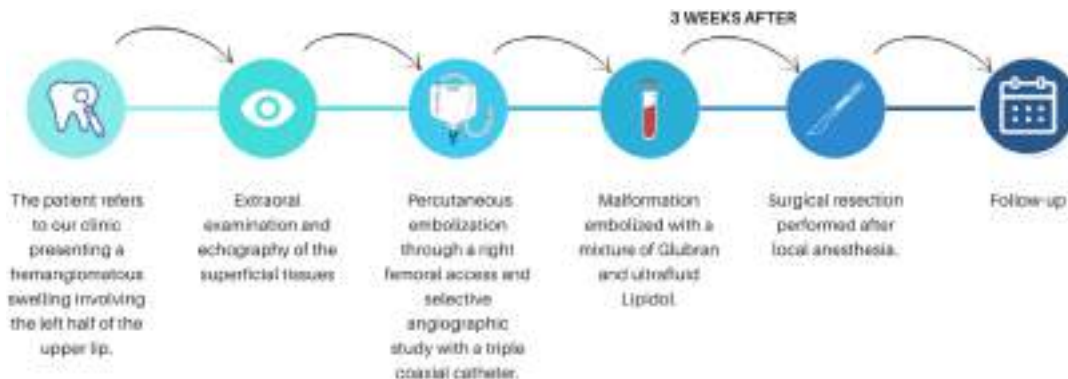

**Ethical approval**

Not Applicable.

**Consent to participate**

Not Applicable.

**Consent to publish**

Not Applicable.

**Funding**

We declare that the Authors have no competing interests as defined by Springer, or other interests that might be perceived to influence the results and/or discussion reported in this paper. The Authors have no relevant financial or non-financial interests to disclose.

The Authors have no conflicts of interest to declare that are relevant to the content of this article.

All Authors certify that they have no affiliations with or involvement in any organization or entity with any financial interest or non-financial interest in the subject matter or materials discussed in this manuscript.

The Authors have no financial or proprietary interests in any material discussed in this article.

**CRedit authorship contribution statement**

**Paolo Appendino:** Conceptualization, Supervision, Project administration. **Luca Guaschino:** Data curation, Methodology, Writing – original draft. **Marta Bezzi:** Validation, Visualization, Writing – review & editing. **Luciano Mosso:** Investigation, Formal analysis, Resources. **Ernesto Scatà:** Investigation, Supervision.

**Declaration of Competing Interest**

The authors declare that they have no known competing financial interests or personal relationships that could have appeared to influence the work reported in this paper.

**Data availability**

Not applicable

**References**

- [1] ISSVA Classification. (<https://www.issva.org/classification>). (accessed on 7 January 2022).
- [2] Wollina U, Langner D, França K, Gianfaldoni S, Lotti T, Tchernev G. Pyogenic granuloma - a common benign vascular tumor with variable clinical presentation: new findings and treatment options. *Open Access Maced J Med Sci* 2017 Jul 13;5(4):423–6. <https://doi.org/10.3889/oamjms.2017.111>. PMID: 28785323; PMCID: PMC5535648.
- [3] Ravi Vaiyapuri, Jacob Mathew<sup>1</sup>, Sivakumar Aandamuthu, Saravanan Srinivasan<sup>2</sup>, Priya Kesavan<sup>3</sup>. Pyogenic granuloma of labial mucosa: a misnomer in an anomolous site. *J Pharm Bioallied Sci* August 2012;4(2):S194–6. | DOI: 10.4103/0975-7406.100269.
- [4] Banjar Assim, Abdrabuh Abrar, Alhabshi Manaf, Parambil Mohamed, Bastos Pedro, Abed Hassan. Labial pyogenic granuloma related to trauma: a case report and mini-review. *Dent Traumatol* 2019. <https://doi.org/10.1111/edt.12537>.
- [5] Huihui Zhou Jun Zhang, Ping Yang Lei Jiang, Yuxi Zhang Hao Wang, Weidong Yao Lingling Sun, Qu Guimei. Intravenous lobular capillary hemangioma: report of a case and review of literature. *Int J Clin Exp Pathol* 2016;9(6):6397–401.
- [6] Jafarzadeh Hamid, Sanatkhani Majid, Mohtasham Nooshin. Oral pyogenic granuloma: a review. *J Oral Sci* 2007;48:167–75. <https://doi.org/10.2334/josnurd.48.167>.
- [7] Sharma Supriya, Chandra Shaleen, Gupta Shalini, Srivastava Saurabh<sup>1</sup>. Heterogeneous conceptualization of etiopathogenesis: oral pyogenic granuloma. *Natl J Maxillofac Surg Jan–Jun 2019;10(1):3–7*. | DOI:10.4103/njms.NJMS.55.18. de Carvalho FK, Pinheiro TN, Arid J, de Queiroz AM, de Rossi A, Nelson-Filho P. Trauma-induced giant pyogenic granuloma in the upper lip. *J Dent Child (Chic)* 2015 Sep-Dec;82(3):168–70.
- [9] Asnaashari M, Bigom-Taheri J, Mehdiipoor M, Bakshi M, Azari-Marhabi S. Posthaste outgrow of lip pyogenic granuloma after diode laser removal. *J Lasers Med Sci* 2014;5(2):92–5. PMID: 25653806; PMCID: PMC4291817.
- [10] Sarwal P., Lapumnuaaypol K. Pyogenic Granuloma. [Updated 2024 Sep 10]. In: StatPearls [Internet]. Treasure Island (FL): StatPearls Publishing; 2025 Jan-. Available from: (<https://www.ncbi.nlm.nih.gov/books/NBK556077/>).
- [11] Gonçalves Eduardo, Sanches José Humberto, Damante Cassia Maria Fischer, Rubira, Taveira Luís Antônio de Assis. Pyogenic Granuloma on the Upper Lip: An Unusual Location. *J Appl Oral Sci: Rev FOB* October 2010;18(5):538–41. <https://doi.org/10.1590/S1678-77572010000500019>.
- [12] Tsai KY, Wang WH, Chang GH, Tsai YH. Treatment of pregnancy-associated oral pyogenic granuloma with life-threatening haemorrhage by transarterial embolisation. *J Laryngol Otol* 2015 Jun;129(6):607–10. <https://doi.org/10.1017/S0022215115001176>.
- [13] Churojana A, Chiewwit P, Chuangsuwanich A, Aojanepong C, Chawalapart O, Suthipongchai S. Embolization of vascular malformations in head and neck regions. A single center experience. *Inter Neuroradiol* 2004 Mar 14;10(1):37–46. <https://doi.org/10.1177/159101990401000103>. Epub 2004 Oct 22. PMID: 20587262; PMCID: PMC3463386.
- [14] Tamaki A, Babajanian E, D'Anza B, Rodriguez K. Lobular capillary hemangiomas: case report and review of literature of vascular lesions of the nasal cavity. *Am J Otolaryngol* 2017 May-Jun;38(3):363–6. <https://doi.org/10.1016/j.amjoto.2017.02.004>.
- [15] Forman D, Goldberg HI. Microembolization and resection of a highly vascular pyogenic granuloma. *J Oral Maxillofac Surg* 1990 Apr;48(4):415–8. [https://doi.org/10.1016/0278-2391\(90\)90443-6](https://doi.org/10.1016/0278-2391(90)90443-6).